ABA:77869861

DM



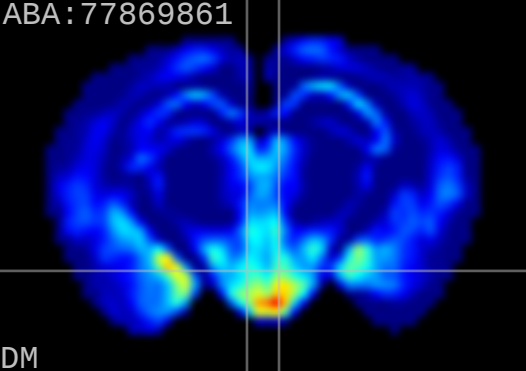

This is a coronal PET scan of a human brain. The image displays metabolic activity using a color scale where blue represents low activity and red/yellow represents high activity. A prominent area of high activity is visible in the posterior midline region, likely corresponding to the posterior cingulate cortex. There are also smaller, less intense areas of activity in the lateral temporal and parietal regions. The image is overlaid with a white crosshair for anatomical reference.